ENDOMETRIOSIS ULTRASOUND WORKSHEET

Routine evaluation of uterus and adnexa including:

UTERUS

Position

ANTEVERTED	RETROVERTED	ANTEVERTED RETROFLEXED

Adenomyosis

FOCAL		DIFFUSE	
Posterior	Anterior	Left	Right

OVARIES:

Endometriomas

RIGHT			LEFT		
mm	mm	mm	mm	mm	mm

Tenderness:

RIGHT Detail:	LEFT Detail:

Mobility:

NORMAL MOBILITY		TETHERED/STUCK	
To uterosacral ligament	To posterior uterus	'Kissing ovaries'	To lateral sidewall

POUCH OF DOUGLAS STATUS:

MOBILE	OBLITERATED				
DEGREE	Filmy adhesions		Partial		Complete
	Right	Left	Right	Left	
LEVEL	Upper uterus		Mid uterus		Retrocervical

Australasian Society for Ultrasound in Medicine
P (61 2) 9438 2078 F (61 2) 9438 3686 E asum@asum.com.au W www.asum.com.au
ACN 001 679 161 ABN 64 001 679 161

ANTERIOR COMPARTMENT:

BLADDER BASE	mm	mm	mm
BLADDER DOME	mm	mm	mm
URETER	Right dilated	Left dilated	

POSTERIOR COMPARTMENT

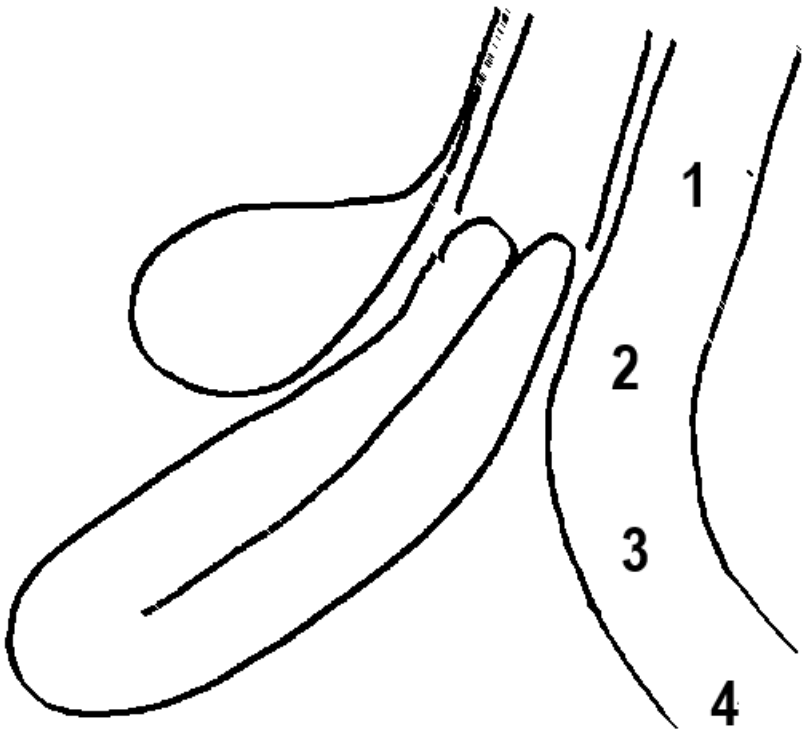
VAGINAL WALL	mm	mm	mm
RECTOVAGINAL SEPTUM	mm	mm	mm
UTEROSACRAL LIGAMENT	Right mm	Left mm	
TENDERNESS	Right	Left	
TORUS UTERINUS	mm	mm	mm

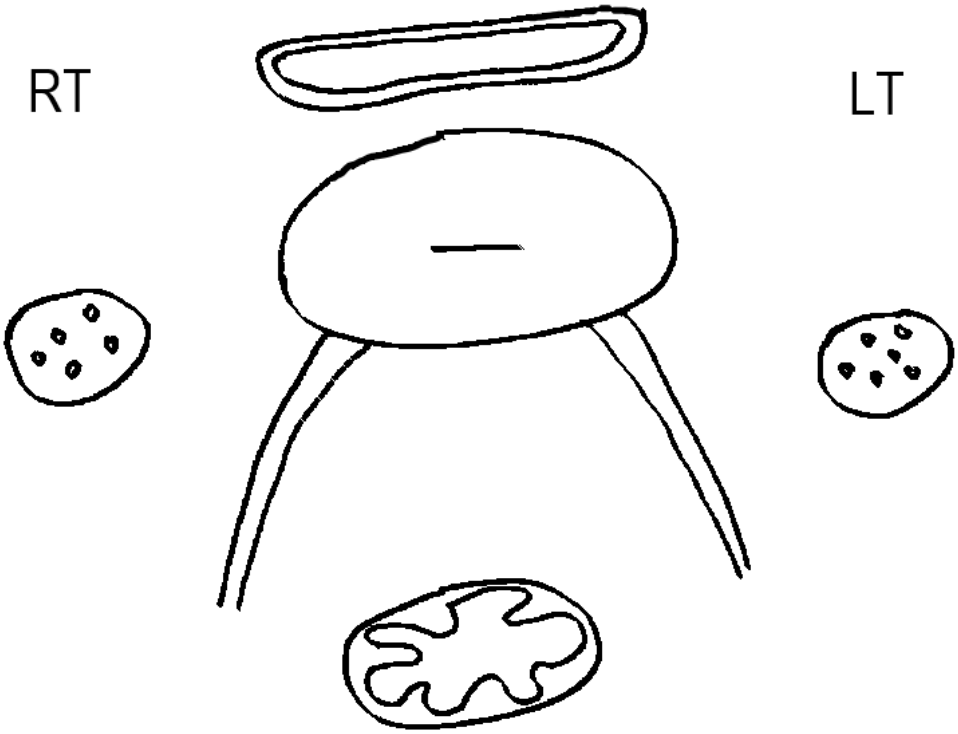
BOWEL

DISTANCE FROM ANAL VERGE		mm		
LESION		mm	mm	mm
LAYER INVOLVED		Muscularis	Submucosa	Mucosa
FREE LYING LOOP		TETHERED / STUCK		
To uterosacral ligament		To vagina	To uterus	To ovary
Right	Left			Right / Left

Comment:

Australasian Society for Ultrasound in Medicine
P (61 2) 9438 2078 F (61 2) 9438 3686 E asum@asum.com.au W www.asum.com.au
ACN 001 679 161 ABN 64 001 679 161





Australasian Society for Ultrasound in Medicine
P (61 2) 9438 2078 F (61 2) 9438 3686 E asum@asum.com.au W www.asum.com.au
ACN 001 679 161 ABN 64 001 679 161